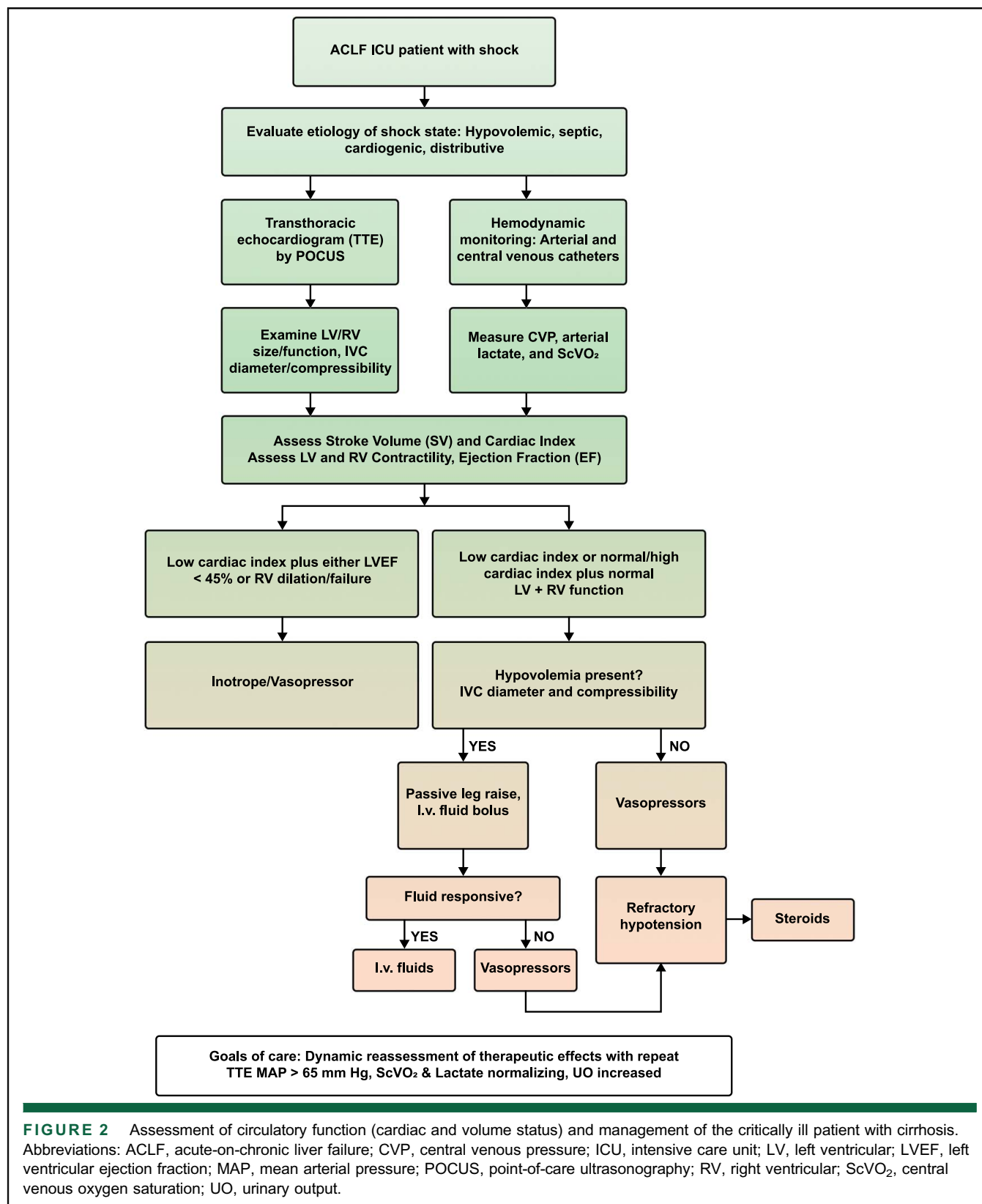




decompensated cirrhosis demonstrate a hyperdynamic circulation with decreased systemic vascular resistance manifested by low arterial blood pressure and increased cardiac output. This pathophysiology is exacerbated

with worsening inflammation in patients with ACLF.^[48,49] In addition to a thorough physical examination, bedside transthoracic echocardiography (TTE) provides additional information regarding the fluid and cardiac