**FIGURE 62-9 Rouleaux formation.** Small lymphocyte in center of field. These red cells align themselves in stacks and are related to increased serum protein levels. (Source: From M Lichtman et al (eds): *Williams Hematology*, 7th ed. New York, McGraw-Hill, 2005; RS Hillman, KA Ault: *Hematology in General Practice*, 4th ed. New York, McGraw-Hill, 2005.)



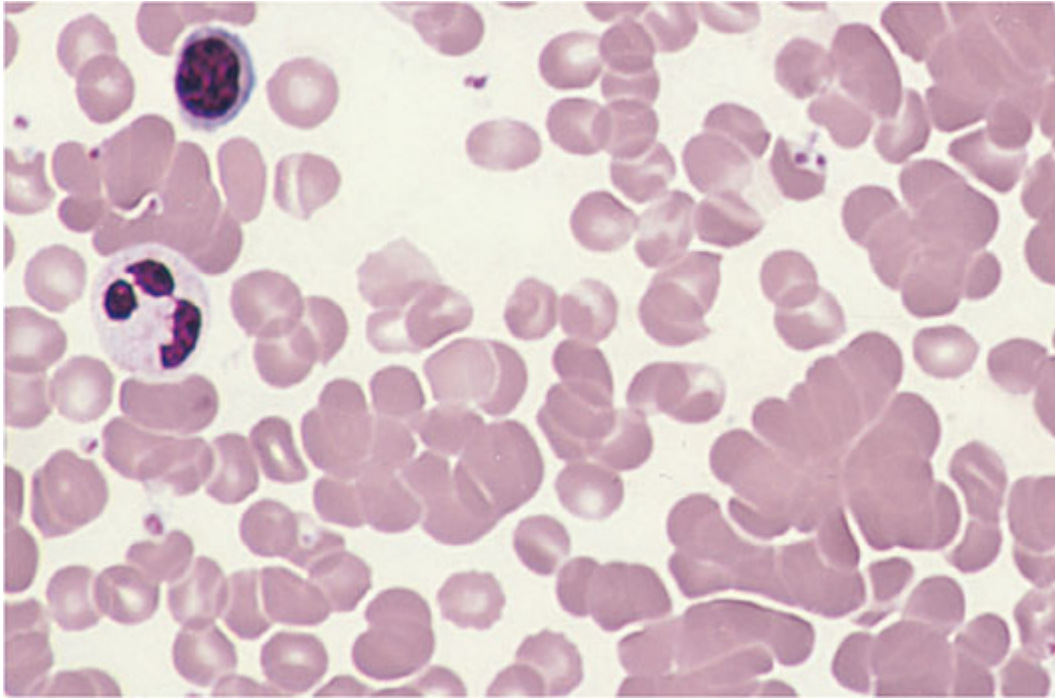

**FIGURE 62-10 Red cell agglutination.** Small lymphocyte and segmented neutrophil in upper left center. Note irregular collections of aggregated red cells. (Source: From M Lichtman et al (eds): *Williams Hematology*, 7th ed. New York, McGraw-Hill, 2005; RS Hillman, KA Ault: *Hematology in General Practice*, 4th ed. New York, McGraw-Hill, 2005.)