

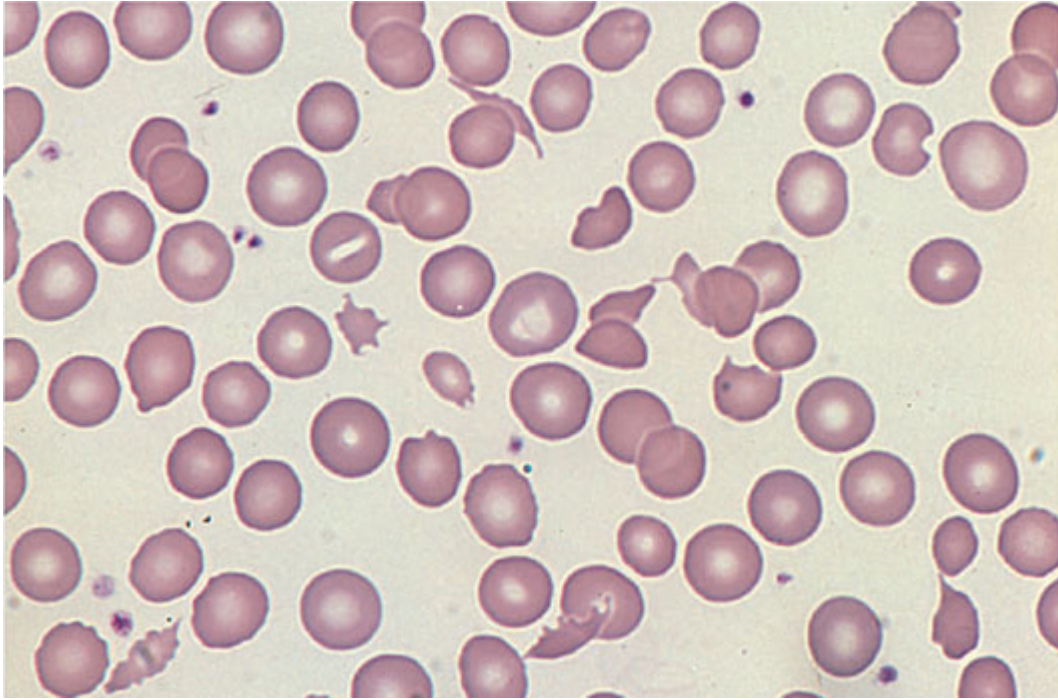


FIGURE 62-11 Fragmented red cells. Heart valve hemolysis. (Source: From M Lichtman et al (eds): *Williams Hematology*, 7th ed. New York, McGraw-Hill, 2005; RS Hillman, KA Ault: *Hematology in General Practice*, 4th ed. New York, McGraw-Hill, 2005.)

